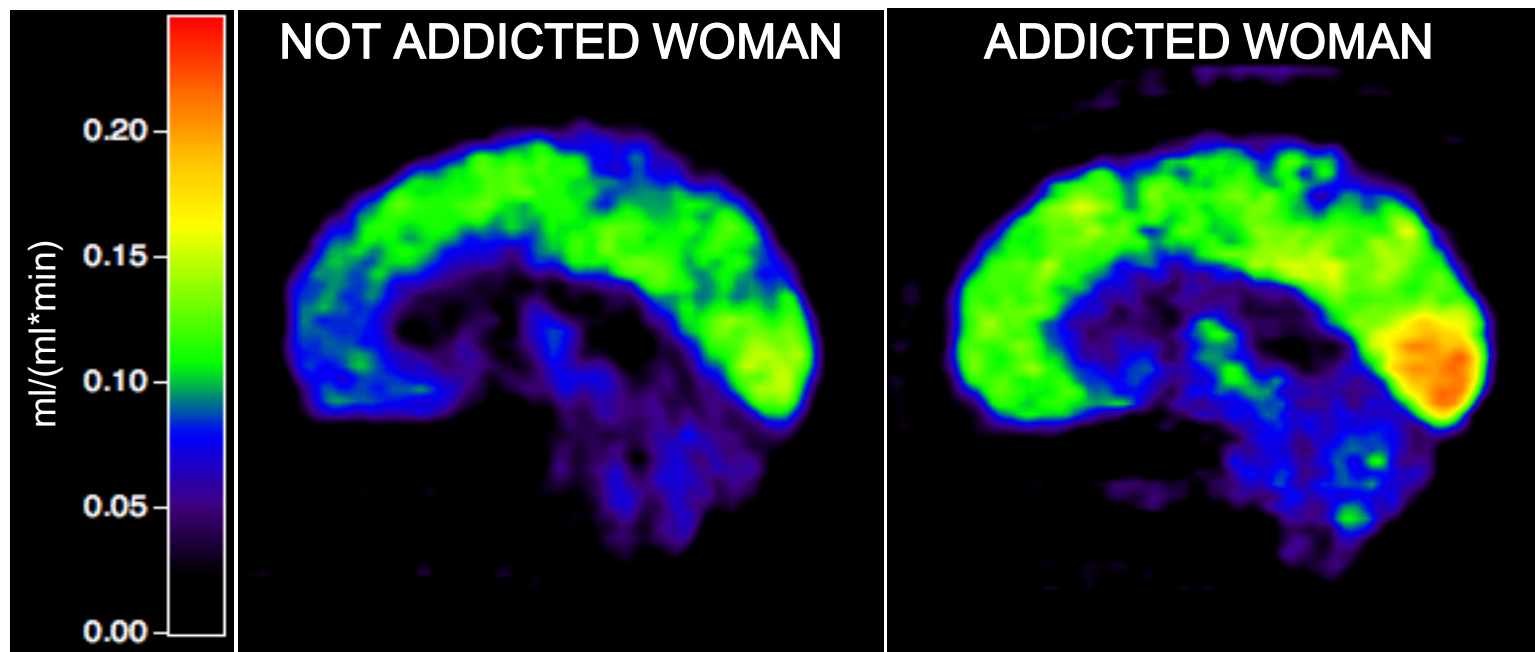




Legend:

Brain sagittal sections showing glucose influx rate constant during palatable stimulation in not addicted (left) and addicted (right) women, assessed by ^{18}F -FDG positron emission tomography technique.